



ward 1B
Dr. Shrivari

R. P. Centre (Eye Centre)

UHID: 108103032
Dept. No. 20250050014718
Clinic No.: 2025/OCULO/320
ANJALI KUMARI 1Y/F
Dr. Rudra yadav

Date: 14/02/2025

Oculoplasty and Oncology
Clinic-Dr. SR/JR OP -V-
R.19

Unit-V WED, FRI

Room No.: 19

252574 108103032

KUMARI

कमरा नंबर
Cabin No.

बजाज का एकक
Bajaj's Unit

Name of the Patient	पुत्र/पुत्री/पत्नी S/D/W	लिंग Sex	आयु Age	पता Address
Anjali Kumari		F	14	

दिनांक DATE	निदान DIAGNOSIS
	(R) Abaxial ^{proptosis} mass (Temporal)

उपचार Treatment

7/2/25

CS/b SR Unit 5 New of clinic (Room 2)

H/O trauma to (R) from ~~abaxial~~ bench corner (wooden)

15 days gap H/O proptosis x 1 month.

Di- (R) abaxial proptosis

Temporal palpable mass

2 Triaduate tumor.

2 orbital foreign body.

Advt

- CECT Orbit + head (urgent)

- F/U to see in OPD / clinic asap

Room (27) new RAK

[1/P Hb, BT, CT.

HIV, HbsAP,

Anti HCV

कृपया इस कार्ड को सुरक्षित रखें तथा अस्पताल में दिखाने के समय हर वक्त साथ लायें।

Kindly keep this Card safely and bring it on your follow-up visits.

1. धूम्रपान निषेध 2. कूड़ा कर्कट केवल कूड़ेदान में ही डालें 3. थूकिये नहीं

1. No Smoking

2. Use Dustbin

3. No Spitting

21/06/25

CBC/LFT/KFT - not done → done on 21/06 - CBC
LFT
KFT
to check before chemo - done 25/6/25 to 29/6/25

Day 1-5

Cap. Aprecept 80 mg 1/2 Cap OD x (5) day

I_j Emcet 1.5 mg
I_j Dexam 1.5 mg | start

IVF N_{1/2} + 5% D₅ + 1:100 KCl + 0.5:100 MgSO₄
@ 50 ml over 6 hours.
after 2 hours

I_j Cisplatin 5 mg / 300 ml N_{1/2} + 5% D₅ + 1:100 KCl
+ 0.5:100 MgSO₄ x 6 hr.

D₁ - DS

CANCER
KIND
ASSIST

I_j Mannitol (20%) 10 ml IV over 6 hours

I_j Etoposide 22 mg / 100 ml NS IV over 2 hours

Day 1

I_j Bleomycin 3.75 mg slow IV Push

↓
- N_{1/2} 2/7/25 to CBC/LFT/KFT

- I_j G-CSF 45 IU SC OD x (5) day

Dr. Amitabh
DM Resident
Pediatric Oncology
DMC - 52671
AIIMS - New Delhi



अ० भा० आ० सं० अस्पताल / A.I.I.M.S. HOSPITAL
बहिरंग रोगी विभाग / Out Patient Department
अस्पताल के अन्दर धूम्रपान मना है / SMOKING IS PROHIBITED IN HOSPITAL PREMISES



OPR-6

बाल चिकित्सा विभाग
UHID: 108103032



Dept No: 20250030007912

अंजलि कुमारी / ANJALI KUMARI

D/O Rudal vadav
1Y 11M 26D / F / (महिला)
bihar, BIHAR, INDIA

General Rs. 0

कमरा / Room
C-210

Queue /
संख्या F67

Unit-III, Paediatric.

बुध, शनि, Wed, Sat



Reporting: 08:50:11
30/07/2025

ब० र० वि० पंजीकृत सं० / O.P.D. Regn. No.

पता / Address

ग
IX

आयु
Age

निदान / Diagnosis

दिनांक / Date

4/8
8-1/2

Ⓡ orbital yst / stage IV / Age < 11y

उपचार / Treatment

MAGIC SR 1.

Details in note book

Adv.

- Flu

on 4/8/25 in POC

Ad

BLOOMING LIVES FOUNDATION

CLEAN AND GREEN AIIMS / एम्स का यही संकल्प, स्वच्छता से काया कल्प

अंगदान-जीवन का बहुमूल्य उपहार / ORGAN DONATION - A GIFT OF LIFE

O.R.B.O., AIIMS, 26588360, 26593444, www.orbo.org Helpline - 1060 (24 hrs service)



प्रधानमंत्री जन आरोग्य योजना
PM-JAY
अधिकारियों के लिए अधिक जानकारी
(pmjay.gov.in)



मेरा अस्पताल
meraaspatha

Plan

→ MRI orbit to see
current status

CPW = D. J. Heene
Sir

→ MRI orbit to see
residual

- Repeat MRI orbit

→ for 4/10/25



Dr Renuka
K Pedona

BLOOMING LIVES FOUNDATION

21/7/25

To,

The Consultants

Kindly assist for

Dr. CISELATIN

[50mg/vial]

- 1 vial

Nikita

② orbital Endodermal Cystic Tumor = Pulm mets

16/7/25

(Post. 3rd cycle) (1/7/25 till 6/7/25)

↓
Post 3 cycles

↓
optd review: s/o significant reduction in mass.

Dr
D/W Rachna Ma'am

- ① Expedite CE-MRI orbit + CNS
CECT chest for pulm met status
- ② To review post-imaging C & Ds. Bhawana

- Inj. Etoposide 22mg/100ml NS IV over 2hrs.
② Inj. Bleomycin 3.75 mg slow IV push -

- Inj. GSF 40 mg SC q 24hly D6 till ANC recovery.
- Typ. Emset (25) 2.5ml. TDS $\leftarrow$ } D6 till D10.
- p. Dexam (4mg) $\frac{1}{2}$ tab BD $\leftarrow$

- Date for chemo from daycare $\rightarrow$ 7/5/25 - 11/5/25

- Arrange chemo -

- NIV in OPD on 10/05/25 CBC/MFI/UR, $\leftarrow$

7/5/25 - etopo / cisplatin

Shivani
SR/PO

Card
~~24/4/25~~ RP in the OPD next week - ~~Wednesday~~ 30/4/25
with CBC/RFT/UA reports

~~Dr. [Signature]~~
se.

30/4/25.

Adis: Right orbital yolk sac tumour / Metastatic /
2 lung mets. | Post cycle 2 PEB
[9/4/25 - 14/4/25]

Advs:

→ CBC/RFT/UA.

→ Cycle 2: :

Day 2 to Day 5

- C. Amcap (Domp) $\frac{1}{2}$ tab TDS.
- Inj. Emset 1mg + Inj. Dexa 1mg
slow IV push.

- IVF $N\frac{1}{2}$ DS + 1.100 Kcl + 0.5.100 $MgSO_4$
@ 50ml/hr x 2hr.

After 2 hrs.

- Inj. Cisplatin 5mg in. 300ml
 $N\frac{1}{2}$ DS + 1.100 Kcl + 0.5.100 $MgSO_4$
X 6 hrs.

- Inj. Mannitol (20%) 10ml IV one
Ghr.

- IVF DNS + 1.100 Kcl @ 50ml/hr x 2hr.

4/8/25

- No oral ulcers
- 3 cycle received
- poor hygiene
- on septum
- CBC
- KFT / RFT
- (Smastlab)
- File in complete

RPC review on 5/8/25

- Total chemo to be given - 4 cycles
- ideally last cycle should be post-op.

Aditya Gupta
Aditya Gupta

05/08/25.

(Rt) Orbital Yolk sac

Tumour / Stage IV

Post 3 # PEB - No chest metast
Primary - PR for surgery.



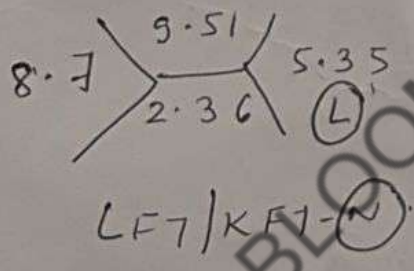

Planned for (R) exenteration
↓ GA on 08/08/25.

No need of PET-CT.

Adv.

07/08/25.

PRBC transfusion at MCH-O.

Ady
 → cefixime 5mg/5ml
 2.5ml HS
 x 3 days

→ Lion

29/9/25
~~29/29/25~~ CBC
 POC clinic / RFT / LFT



29/9/25

ClO, (R) orbital yolk sac tumour

Age 4y
 Magic / OR - I

~~Rema~~

completed 4# PEB

orbital exenteration done on 16/8

COUGH

vital stable

CB c → 9.2 $\xrightarrow{9120}$ 5316
 1710

RS / CVS / PA / CNS map

RS: AE = BS clear

completed 4# PEB

② Div @ next OPD visit 28/5/25
Wed 3AM
Unit ③

τ CBC
LFT / RFT

dtp / Bhcu / xray

27/5/25

17/5/25

Extragenital (Rt. orbital) Endodermal sinus tumor
Metastatic (Stg. IV) [Lung] / SR 1 / Post 2# PER

Last PER (7/5 - 11/5/25)

- Developed fever without focus - 15/5/25
Started on Zosyn & Amikacin
- Afetivile x 24 hrs.
No fresh concerns.

MRI scan
d/t 4/6/25

Adv
- Cont Zosyn Amikacin via GN basis

- Ck Blood c/s

- CBC

- f/u FN SR - Day Care - 19/5/25 5pm

Expedite d/t CT Chest

3/9/25 :

(R) orbital yolk sac tumor.

Stage IV
MAGIC SR-1.



3 # PEB



PR



orbital exenteration done
on 16/8/25.



HPE: Sack shows histiocyte infiltration
and residual yolk sac tumor.

Plan:

- Last chemo cycle. cycle # 4 to give as post op consolidation
- Do CBC, RFT, UFT, AFP today
- 5 day long chemo date _____

(210 Sister Moi)

Inj. Emeset 4mg iv push. } $D_1 \rightarrow D_5$
 Inj. Dexa 2mg iv push. }
 C. Aprecap 80mg $\frac{1}{2}$ tab $D_1 \rightarrow D_3$.



15/9/25 to 19/9/25
 D_1 to D_5
 ivf DNS + (1:100) KCl + (0.2:100) MgSO₄ @ 50 mL/hr x 8 hours.
 qh after hydration start

Inj. CISPLATIN 5mg / 100 mL NS iv over 6h

Inj. MANNITOL 10 mL iv over 6h

Inj. ETOPOSIDE 25mg / 100 mL NS iv over 1h

D_1 only Inj. BLEOMYCIN 4mg iv push. → given 15/9/25
 Smidhu



Syp. Emeset 5mL TDS

Inj. G-CSF 50mcg s.c OD for 5 days

f/u c 1/10/25 c CBC/RFT/UT/AFP.

Smidhu
 St.

21/7/25

Endodermal
cystic tumor

metastatic

Post 3#
PEB

surgery review pending

last chemo

reassessment CT → 29/8

MR2 → 28/8/25

↓

operational review pending

Adv

✓ to expedite MR2 & CT chest } for reassessment

✓ tentative date for C#4: 26/7/25

↓

to add for waitlist for next chemo

Ham

✓ c/d/w Prof. Rishi Mishra & Prof. M. Jans m'ar

↓

to try for MR2 + sedation

tomorrow at 8:30 AM

✓ w/c 23/7/25
E. Chhabra / LK.

Dr. SATYENDRA BATRA
Senior Resident
Pediatric Oncology
Dept. of Pediatrics
All India Institute of Medical Sciences
New Delhi-110029

Department of Pediatrics
Division of Pediatric Oncology
II India Institute of Medical Sciences, New Delhi

CK-102594

CK 102594



शरीरमाद्यं खलु धर्मसाधनम्

Patient Note Book

Name: Anjali Kumari

JHID: 108103032

Diagnosis: GCT

Ph: 7870481394
Reporting: 09:40:30
10/09/2025

General Rs. 0
Up Patient

Ph: 7870481394
Reporting: 09:40:30
10/09/2025

General Rs. 0
Follow Up Patient

Reporting: 09:40:30
10/09/2025

General Rs. 0
Follow Up Patient

LI/29042501757
ANJALI KUMARI

21/5/18

Ⓡt Orbital
Metastatic

Endodermal sinus tumor | SR1 | Post 2# PEB

FN on IV Zosyn/Ambic - D3.

Afebrile x 4 days.

PCT : 0.80
(19/5/18)

Adv.:

→ Re-arrangement MRI Brain dated
on 4/6/2018.

→ To expedite CECT chest
for re-arrangement.

→ QR CBC Rfe/Ur → Smart lab.

→ Cont. IV Abx till ANC
is available.

→ N/V in OPD on 24/05/2018
CBC Rfe/Ur

24/5/25

IV antibiotics was stopped on 21/5/25 (Shivani
SR/10).
Afebrile.

Post 2# PEB (Last 7/5 - 11/5/25)

7.1 > $\frac{8410}{360}$ < 3.09L

LFt/Rft ⊕ N

Reason MRI d/t 4/6/25

CF Chest d/t 12/6/25 — to expedite

ब. रो. वि. कार्ड
O.P.D. Card

डा. राजेन्द्र प्रसाद नेत्र विज्ञान केन्द्र
अ. भा. आयु. सं., नई दिल्ली-110029

Dr. Rajendra Prasad Centre for Ophthalmic Sciences
A.I.I.M.S., New Delhi-110029

यू.एच.आई.डी. संख्या
UHID No.



नेत्र अंगुष्ठावस्था है
जो आप ही से सकते हैं

अनुभाग व दिन
Section and Day V
मंगलवार व शुक्रवार
Tuesday & Friday

कमरा नंबर
Cabin No.

आचार्य एम.एस. बजाज का एकक
Prof. M.S. Bajaj's Unit

रोगी का नाम Name of the Patient	पुत्र/पुत्री/पत्नी S/D/W	लिंग Sex	आयु Age	पता Address
Anjali kumar	ly 6 man	F.		

दिनांक DATE	निदान DIAGNOSIS	उपचार Treatment
5/3/25		<u>NRC review under unit V.</u> Assis RE orbital tumor with exopore keratopathy & (R) orbital compartment syndrome Repeat NRC review i/v/o vascularity of the lesion!

कृपया इस कार्ड को सुरक्षित रखें तथा अस्पताल में दिखाने के समय हर वक्त साथ लायें।

Kindly keep this Card safely and bring it on your follow-up visits.

- धूम्रपान निषेध 2. कूड़ा कर्कट केवल कूड़ेदान में ही डालें 3. थूकिये नहीं
1. No Smoking 2. Use Dustbin 3. No Spitting

ब. रो. वि. कार्ड O.P.D. Card

डा. राजेन्द्र प्रसाद नेत्र विज्ञान केन्द्र
अ. भा. आयु. सं., नई दिल्ली-110002

Dr. Rajendra Prasad Centre
A.I.I.M.S., New Delhi-110002

यू.एच.आई.डी. संख्या
UHID No.

रोगी का नाम
Name of the Patient

दृष्टि



यह अनुमति पत्र है
जो आपको देने का है

अनुभाग व दिन
Section and Day
मंगलवार व शुक्रवार
Tuesday & Friday

कमरा नंबर
Cabin No.



UHID: 108103032

ABHA:

Dept No: 20250050014718

अंजलि कुमारी / ANJALI KUMARI

D/O Rajesh Yadav
14/6/2025

Bihar, 81401, INDIA

Mob: 900081394
New Patient

General Rs. 0

संख्या / Queue 11

कमरा / Room: 6B

Unit-III

RPC/OPD

Dr. SR/R-III R.93

TUE, FRI

मंगल, बुक



Registration time:

04/02/2025 08:40:10 AM

दिनांक DATE	निदान DIAGNOSIS	उपचार Treatment
CEMRI (25/01/2025) (20x27x25mm) well defined encapsulated an trochonal mass lesion displacing SR and encasing optic nerve.		C/o trauma to RE X 1month with wooden object flb watering of RE + redness - also proptosis Restricted movements superiorly Medial, lateral Int (N)
		Adv: ①. Oculoplasty opinion

कृपया इस कार्ड को सुरक्षित रखें तथा अस्पताल में दिखाने के समय हर वक्त साथ लायें।
Kindly keep this Card safely and bring it on your follow-up visits.

- धूम्रपान निषेध 1. No Smoking
- कूड़ा कर्कट केवल कूड़ेदान में ही डालें 2. Use Dustbin
- थूकिये नहीं 3. No Spitting

1A/6/25

cycle 2 received

2) CBC ✓

AFB
Befor beg ✓

3) On Septisan

10

cycle 1 ✓

cycle 2 ✓

7/1/25

AFB
1/6/25

(N)

CBC (N)

Extragenital
(P) orbit
malaria hyp

CBC - regulation
for need for system
new also on 11 new

- RBC
evaluate eye status
- bandage ? infection

~~2/7/25~~
2/7/25
RC feedback
19/6/25
2/7/25

nutritionist



डॉ. रचना सेठ
Dr. RACHNA SETH
आचार्य / Professor
बालरोग चिकित्सा विभाग / Department of Pediatrics
AIIMS, New Delhi-110029

ब. रो. वि. कार्ड O.P.D. Card

दृष्टि



अनुभाग व दिन
Section and Day V
मंगलवार व शुक्रवार
& Friday

कमरा नंबर
Cabin No.

डा. राजेन्द्र प्रसाद नेत्र विज्ञान केन्द्र

अ. भ.

Dr. Ra

A.I.I.M

यू.एच.

UHID

Nar



UHID: 108103032
ABHA:
anjalikumar_12001@abdm
Dept No: 20250050014713

रंजलि कुमारी / ANJALI KUMARI

E/O rudal yadav
2 / IM 180 / F
Bihar, BIHAR, INDIA

General Rs 0

संख्या / Queue 21
कमरा / Room: 35A
Unit-V
RPC OPD

Dr SR/JR -V- R 35A

TUE



Registration time:
23/09/2025 10 08 37 AM

का एकक
nit

पता
address

दिनांक DATE	निदान DIAGNOS	उपचार Treatment
23 SEP 2025		Flu/40 (L) s/p enucleation for yolk sac tumor s/p 4th cycle (last chemo for tumor consolidation) Adv RNo (1) 2:30pm (Friday) for consultation opinion

कृपया इस कार्ड को सुरक्षित रखें तथा अस्पताल में दिखाने के समय हर वक्त साथ लायें।

Kindly keep this Card safely and bring it on your follow-up visits. (usm)

- धूम्रपान निषेध
- कूड़ा कर्कट केवल कूड़ेदान में ही डालें
- थूकिये नहीं
1. No Smoking
2. Use Dustbin
3. No Spitting

② DAY CARE

2516

Reported @ 9.30 AM

2 Rx Cisplatin 20mg

To be slotted @ mc9105A
beds from 28/6/25

R10 @ POC on 30/6/25 Monday
in case admission 2 PM
is not adjusted

1
a nikit

[POC SR]

दिनांक - Date

उपचार - Treatment

He is RPE OPM (35A)
after one more scheduled
on 16/7/25
to decide further plan of
Mr ..

Dr. ANTRIKSH WAHI
Senior Resident
Centre for Ophthalmic Science

08/7/25

Allan Day
in Dhamola

08/7/25

Dr. ANTRIKSH WAHI
Senior Resident

Centre for Ophthalmic Science
ANMS, New Delhi-110029

इनकी पूर्ण रक्षा कीजिए ताकि ये आपकी रक्षा कर सकें।

Eyes are God's most precious gift to man kind and eye donation is the most noble deed.

Take full care of them so that they can take care of you.

F/V OPD - 21/5/25

~~Sikany~~

19/5/28
Blood cls.
contaminated

for review @ PANCARE (05)

Blood cls.
WBC
PCV

afebrile for 36hrs

no clinical tox of infection

non-neutropenic

Blood cls ~ contaminants

Advise - ① TIS CBC/PCV ✓ (sent)
wt ~ 7.5kg Rpt Blood cls

② TID ~~Stop~~ is Abx

↓ (switch to oral if non-neutropenic)
③ [Syr. Levofloxacin 3ml QD x 5
[125mg/5ml]]

④ Adv on allslar
c reports

for early surgical resection.

③ To h/w tomorrow for Dates of imaging
(2pm) (217) on 17/7/25
(Dr Nikita)

17/7/25

⑫ omial endodermal
brain tumor / lung
mets

no active complaints

assessment

CI chest - date to be taken

MRI orbit + brain - 18/8/25
(to expedite)

received C# 3 PEB
1/7 - 6/7

no active complaints

Adh

N/V 21/7/25
at 2pm

for expediting
MRI.
in POC.

श्री. वि. कार्ड O.P.D. Card

साद नेत्र विज्ञान केन्द्र



नेत्र अप्रत्यक्ष उपहार है
जो आप ही दे सकते हैं

अनुभाग व दिन
Section and Day
मंगलवार व शुक्रवार
Tuesday & Friday

कमरा नंबर
Cabin No.



UHID: 108103032
ABHA:
anjali.kumar_12001@ebdm
Dept No: 20250050014718

संख्या / Queue 12
कमरा / Room: 35A
Unit-V
RPC OPD

अंजलि कुमारी / ANJALI KUMARI

Dr. SR/JR - V-R.35A

D/O Nidaliyadav
1Y 11M 26D / F
Bihar, INDIA

TUE, FRI
मंगल, शुक्र



Registration time:
01/08/2025 09:36:02 AM

General Rs. 0

137

दिनांक
DATE

निदान
DIAGNOSIS

Blepharospasm
उपचार Treatment

01 AUG 2025

Recv 1 2pm

Follow consultant W-S
Ras 2 Extent of lesion
Fol admission 1CA

05 AUG 2025

Friday (8/July/25)

h/o - 8.10 (22/7/25)
paediatric oncology
opinion for
any need for
whole body PETCT

marked 1B
8 am.
Consider blood transfusion
before surgery
HUS

कृपया इस कार्ड को सुरक्षित रखें तथा अस्पताल में दिखाने के समय हर वक्ता साथ लायें।

Kindly keep this Card safely and bring it on your follow-up visits.

- धूम्रपान निषेध 1. No Smoking
- कूड़ा कर्कट केवल कूड़ेदान में ही डालें 2. Use Dustbin
- थूकिये नहीं 3. No Spitting

Adv - Expedite CT Chest
- MRI d/t 4/6/25

- f/u 9/6/25 POC 2pm ~ CBC
RFI/LFT
AFP

[Signature]

11/6/25

Stage IV (R) osteoblast EST/SR 1/Post 2# PER.

Reassessment

* MRI Redated 11/6/25 URI → 13/06/25. (PAC done).
CT Chest tomorrow → Daycare Sam/NPO.
(dated)

2nd PER → 7/5 - 11/5.

$$\begin{array}{r} 8.3 \overline{) 16210} \quad 5.37L \\ \underline{4790} \end{array}$$

$$AFP = 3.6.$$

plan

- ① ~~CT/MRI~~ LDH / B HCG → Today.
- ② CT / MRI to be done.
- ③ N/V 14/06/25

[Signature]

DR. G. SHRAVANI REDDY
Senior Resident
Pediatric Oncology
All India Institute of Medical Sciences
New Delhi - 110029

10/5/25

Anjali / 21 mo / fch

Ⓡt Orbital malignant GER



Assis?

"Endocranial sinus
toma"

[Extragonadal / stage IV / cr. mets] ~ 50% as per M2 LSC

- cycle 2 day 2 chemo ongoing @ daycare
no clinical complaints

counts 8.4 / 10.930 / 10.26120 Rt 11241 - (20)

Advice : ① Response assessment

arms - CT chest

MRJ orbit } from gun

Diagnostic Work UP & Risk Stratification

- symptomatic for 2.5 months with (R) eye proptosis and gradually progressive painful loss of vision
- LDH = 294 U/L; β HCG = 0.2; AFP = 2542 ng/ml.
 - (R) eye biopsy: undifferentiated tumor cells arranged around blood vessels, microcystic pattern and Schiller-Duval bodies with numerous mitoses. Immunostains (P) for CAU4, PLAP, CK and GATA-3. Negative for Desmin.
 - MRI orbit: homogeneously enhanced mass in superior region of orbit with intracranial space involvement with bulge and proptosis.
 - CECT chest: Rt upper lobe 3cm nodule s/o lung metastasis.

Name of treatment protocol (R) orbital yolk sac tumor with lung metastasis $\rightarrow$ given PEB

दिनांक - Date

उपचार - Treatment

29 JUL 2025

NRC review of scan

Yolk sac tumor

to count in ~~report~~ for yolk cycle

NAC

NRC review
11:30am
29/7/25

29/7/25

Friday OPD

01/08/2025
OPD

E. D. Human
Medms

9:00 AM

Dr. R. K. Singh

नेत्र ईश्वरीय सर्वश्रेष्ठ उपहार है जिनका मनुष्य जीवन में दान करना
इनकी पूर्ण रक्षा कीजिए ताकि ये आपकी रक्षा कर सकें
Eyes are God's most precious gift to man kind and eye donation is the most noble deed.
Take full care of them so that they can take care of you.

Dr. R. K. Singh
Centre for Ophthalmic Science
Almas, New Delhi-110029

ब. रो. वि. कार्ड
O.P.D. Card

डा० राजेन्द्र प्रसाद नेत्र विज्ञान केन्द्र
अ० भा० आयु० सं०, नई दिल्ली - 110029

Dr. Rajendra Prasad Centre for Ophthalmic Sciences
A.I.I.M.S. New Delhi



नेत्र अंगुष्ठ उपहार है
जो आप ही दे सकते हैं

अनुभाग व दिन
Section and Day
मंगलवार व शुक्रवार
Tuesday & Friday

V

कमरा नंबर
Cabin No.



UHID: 108103032
ABHA:

Dept No: 20250050014718

अंजलि कुमारी / ANJALI KUMARI

D/O Udalyadav
1Y 11M 14D / F
Bihar BIHAR, INDIA

General Rs. 0

संख्या / Queue 21
कमरा / Room: 35A
Unit-V
RPC OPD

Dr. SR/JR - V-R.35A

TUE, FRI
मंगल, शुक्र



Registration time:
18/07/2025 10:12:28 AM

उपचार Treatment

18 JUL 2025

75% reduction
in protein

02/07/25
R/A
P/B

(P)

Biopsy
tissue
4th class cycle r. new
imaging
Compare from previous (photo in parent's phone).
(Dr. Anshul)

कृपया इस कार्ड को सुरक्षित रखें तथा अस्पताल में दिखाने के समय हर वक्त साथ लायें।
Kindly keep this Card safely and bring it on your follow-up visits.

- धूम्रपान निषेध 1. No Smoking
- कूड़ा कर्कट केवल कूड़ेदान में ही डालें 2. Use Dustbin
- थूकिये नहीं 3. No Spitting

दिनांक - Date

उपचार - Treatment

01/08/25

C/S/B Prof Rachna Meel

for: (R) chromosomal Yolk sac tumor

To discuss & peer review on
total no. of chromosomal aberrations
in Hb

Chromosomal aberrations / Regeneration

F/U in OPD (BSA)

Dr. Himani

(Tuesday) at 9am

नेत्र ईश्वरीय सर्वश्रेष्ठ उपहार है जिनका मनुष्य जीवन में दान करना परमश्रेष्ठ है।
इनकी पूर्ण रक्षा कीजिए ताकि ये अपनी रक्षा कर सकें।
Eyes are God's most precious gift to man kind and eye donation is the most noble deed.
Take full care of them so that they can take care of you.

23/7/25
ET-Scap
C29/7/25

CBC
HT 12F
3 cycle completed
On Sep 6/25

Protocol
summary

8.4 kg

DW
not reset

WHP

Hill
post
SX

C10

Orbital yolk sac tumor.
Extragenital / stage - IV / Age < 11y.

MAGIC - SR 1.

post #3 PEB. 2/7/25.

True for #4 (last #).

Plan

- Proceed for #4 as below after 30/7/25
- Reassessment MRI dated 29/7.

- RPC RU for SX post 4 # if cancellable

Rx

• Prechemo

- IV. Dexa 2y + Emeset 2y IV.

• chemo

- IVF DNS 1:100 kcal + 0.5:100 mg seq.

@ 500 ml/hr x 8 hrs. ↓ After 2h

D₁

- IV. Cisplatin 50 mg / 500 ml NS IV @ 6 hrs

D₂

- IV. Mannitol 100 ml IV over 6 hrs

D₃

- IV. ~~Bleomycin 4 mg IV push~~

D₄

- IV. Etoposide 25 mg / 100 ml NS IV @ 2h

D₅

only D₁ { - IV. Bleomycin 4 mg IV push

• post chemo

- sup Emeset 5 mg TDS x 3 days.

- ~~sup Dexa~~ - IV. G-CSF 500 mg SC OD

D₆ - D₁₂

19 - RU CBC, AFP, LDH on 30/7/25 for #4.

ब० रो० वि० कार्ड
O.P.D. Card

डा० राजेन्द्र प्रसाद नेत्र विज्ञान केन्द्र
अ० भा० आयु० सं०, नई दिल्ली - 110029

Dr. Rajendra Prasad Centre for Ophthalmic Sciences
A.I.I.M.S., New Delhi-110029

यू०एच०आई०डी० संख्या

UHID No.

10810303

आचार्य एम. एस. बजाज का एकक

Prof. M. S. Bajaj's Unit

दृष्टि



नेत्र अमृत्य उपहार है
जो आप ही दे सकते हैं

अनुभाग व दिन
Section and Day
मंगलवार व शुक्रवार
Tuesday & Friday

V

कमरा नंबर
Cabin No.

रोगी का नाम Name of the Patient	पुत्र/पुत्री/पत्नी S/D/W	लिंग Sex	आयु Age	पता Address
Amal				
दिनांक DATE	निदान DIAGNOSIS	उपचार Treatment		
22/11/25		(b2) (R) S/R done. (R) ant ocupl - hms		

कृपया इस कार्ड को सुरक्षित रखें तथा अस्पताल में दिखाने के समय हर वक्त साथ लायें।
Kindly keep this Card safely and bring it on your follow-up visits.

- धूम्रपान निषेध
 - कूड़ा कर्कट केवल कूड़ेदान में ही डालें
 - थूकिये नहीं
1. No Smoking 2. Use Dustbin 3. No Spitting

62

ब. रो. वि. कार्ड O.P.D. Card

डा. राजेन्द्र प्रसाद नेत्र विज्ञान केन्द्र
अ. भा. आयु. सं., नई दिल्ली-110029



नेत्र अस्पताल, नई दिल्ली
जो आप ही हैं, हमारे हैं।

अनुभाग व दिन
Section and Day V
मंगलवार व शुक्रवार
Tuesday & Friday

कमरा नंबर
Cabin No.



UHID: 108103032

ABHA:

Dept No: 20250050014719

अंजलि कुमारी / ANJALI KUMARI

D/O rudal yadav

2Y 22D / F

Bhar BHAR INDIA

Mob: 7870481394

Follow Up Patient

General Rs. 0

संख्या / Queue 20

कमरा / Room: 36A

Unit-V

RPC OPD

Dr. SRJUR - V.R. 36A

TUE



Registration time:
26/08/2025 09:57:41 AM

राज का एकक
s Unit

पता
Address

DATE

DIAGNOSIS

उपचार Treatment

26 AUG 2025

Acty

① chronic

② 10 cups

③ pending

10 days

④ Ant-xin

Use repeat

(hid spainy)

hmr
S/nr

कृपया इस कार्ड को सुरक्षित रखें तथा अस्पताल में दिखाने के समय हर वक्त साथ लायें।

Kindly keep this Card safely and bring it on your follow-up visits.

1. धूम्रपान निषेध
2. कूड़ा कर्कट केवल कूड़ेदान में ही डालें
3. थूकिये नहीं
1. No Smoking
2. Use Dustbin
3. No Spitting



शरीरमाद्यं खलु धर्मसाधनम्

अ० भा० आ० सं० अस्पताल / A.I.I.M.S. HOSPITAL

बहिरंग रोगी विभाग / Out Patient Department

अस्पताल के अन्दर धूम्रपान मना है / SMOKING IS PROHIBITED IN HOSPITAL PREMISES



एकक / Unit

विभाग / Dept.

नाम / Name

बाल चिकित्सा विभाग

UHID: 108103032

ABHA:

anjalikumari_12001@abdm

Dept No: 20250030007912

Clinic No: 2025/POC/131

अंजलि कुमारी / ANJALI KUMARI

D/O rudal vadav

2Y 1M 25D / F/(महिला)

bihar, BIHAR, INDIA

General Rs. 0

Follow Up Patient

कमरा / Room

C-210

OPR-6

Queue /
संख्या

F41

Unit-I, POC

gn. No.

पता / Address

सोम



Reporting: 02-02-12
29/09/2025

निदान / Diagnosis

दिनांक / Date

33

उपचार / Treatment

8-3R

Mon 4/10/25



Dr. REMA KURADE
Senior Resident
DM Pediatric Oncology
Department of Pediatrics
AIIMS, New Delhi-110029

To Dharamshala

kindly

provide accomodation



Dr. REMA KURADE
Senior Resident
DM Pediatric Oncology
Department of Pediatrics
AIIMS, New Delhi-110029



प्रधानमंत्री जन आरोग्य योजना
(pmjay.gov.in)

CLEAN AND GREEN AIIMS / एम्स का यही संकल्प, स्वच्छता से काया कल्प

अंगदान-जीवन का बहुमूल्य उपहार / ORGAN DONATION - A GIFT OF LIFE

O.R.B.O., AIIMS, 26588360, 26593444, www.orbo.org Helpline - 1060 (24 hrs service)



My Hospital
meraaspatal.nhp.gov.in

दिनांक - Date

उपचार - Treatment

23/9/18

Tocnyim upm rustpatts
the free Bure j' sample
y free from

Acc to pedo maly
Hanned for only
4 cycles of
chemo

tumor

Adv

HA Friday

NO ① 2:30 pm

Turner
SK

नेत्र ईश्वरीय सर्वश्रेष्ठ उपहार है जिनका मनुष्य जीवन में दान करना परमश्रेष्ठ है।
इनकी पूर्ण रक्षा कीजिए ताकि ये अपनी रक्षा कर सकें।

Eyes are God's most precious gift to man kind and eye donation is the most noble deed.
Take full care of them so that they can take care of you.

दिनांक - Date

उपचार - Treatment

02 SEP 2025

Post op Day

HP 6
sp leukocyte
infiltration in
the vulva cavity
& sclera
Residual tumor
in vulva cavity

(R) orientation
socket healthy

Adv
- histology
~~Referral~~ Referral
for post op
chemo
therapy

Tum

नेत्र ईश्वरीय सर्वश्रेष्ठ उपहार है जिनका मनुष्य जीवन में दान करना परमश्रेष्ठ है।

इनकी पूर्ण रक्षा कीजिए ताकि ये अपनी रक्षा कर सकें।

Eyes are God's most precious gift to man kind and eye donation is the most noble deed.

Take full care of them so that they can take care of you.

19/6/25

Stage IV - (R) orbital EST/SR 1/Post 2 # PGB

Prophylaxis

RPC registration done - advised to follow after 3 cycle

Next clono 7/5 to 11/5

No complaint at present

Adv: Tell date from Dayana for next clono.

avoid 28/8.

- Next CBC done on 11/6/25

5 day
Cisplatin - 5 day

- Rlv $\bar{c}$ CBC on 21/06/25

LFT
KFT

will check + clono

RC discussion

PR (+)

30% reduction in mass
enlargement of solid component of
globe phthisis

CT scan - left lower infection - ? bronchitis

breast mass - Rt UL L in size

25/6/25
29/6/25

LC2106251991 108103032



Miss_

LH21062501387 108103032



Miss_ ANJALI_KUMARI

ब. रो. वि. कार्ड
O.P.D. Card



अनुभाग व दिन
Section and Day V
मंगलवार व शुक्रवार
Tuesday & Friday

कमरा नंबर
Cabin No.

डा. राजेन्द्र प्रसाद नेत्र विज्ञान केन्द्र



UHID: 108103032

ABHA:

Dept No: 20250050014718

संख्या / Queue 13

कमरा / Room: 35A

Unit-V
RPC OPD

अंजलि कुमारी / ANJALI KUMARI

Dr. SR/JR -V- R.35A

D/O rudal yadav
1Y 8M 29D / F
bihar, BIHAR, INDIA

TUE, FRI
मंगल, शुक्र

Follow Up Patient

General Rs. 0

Registration time:
02/05/2025 10:38:53 AM

जाज का एकक
's Unit

पता
Address

दिनांक
DATE

निदान
DIAGNOSIS

उपचार Treatment

2 MAY 2025

Fluoro Embolization
3rd chemo
8/9 2 cycles of chemo.

27 MAY 2025

BLOOMING LIVES FOUNDATION

डॉ. हिमानी ठाकुर / Dr. HIMANI THAKUR
वरिष्ठ रेसिडेंट / Senior Resident
डा. राजेन्द्र प्रसाद नेत्र विज्ञान केन्द्र,
Dr. R.P. Centre for Ophthalmic Sciences
अ.भा.आ.स. नई दिल्ली / A.J.J.M.S. N. Delhi-29

कृपया इस कार्ड को सुरक्षित रखें तथा अस्पताल में दिखाने के समय हर वक्त साथ लायें।

Kindly keep this Card safely and bring it on your follow-up visits.

- धूम्रपान निषेध 1. No Smoking
- कूड़ा कर्कट केवल कूड़ेदान में ही डालें 2. Use Dustbin
- थूकिये नहीं 3. No Spitting



Dr. Rajendra Prasad Centre For Ophthalmic Sciences
ALL INDIA INSTITUTE OF MEDICAL SCIENCES (AIIMS), New
Delhi, 110029

Discharge Report
PROVISIONAL DISCHARGE CERTIFICATE

(A)

25-1449

UHID : 108103032
Name: Miss ANJALI KUMARI
Age/Sex: 2 years 10 days / Female
Ward Name: RPC 1B
Address: Bihar, BIHAR, INDIA

Cr No: R-033526-25
Department: R. P. Centre (Eye Centre)
Unit: Unit-V
Bed No.: 137

108103032

Drug Allergy, if any :- []

RPC

Date of Admission: 08/08/2025 11:49:54 AM
Date of Discharge: 15/08/2025 09:06:00 PM

ICD Code: C69.6
ICD Description: Malignant neoplasm Orbit

Diagnosis

RE BIOPSY PROVEN (CHEMOREDUCTION -
3 CYCLES) PRIMARY ORBITAL YOLK SAC
TUMOR (STAGE 4)

Investigation

Systemic NO SI

Ocular

VA
RE NOT RESPONSIVE
LE FOLLOWS OBJECTS

Treatment/Operative Procedure

Surgeon DR HIMANI
Date 14/08/2025

Surgery

RE EXENTERATION PLUS LE EUA UNDER GA
INTRAOP: SUPEROLATERAL AND
INFEROMEDIAL BONY RIM IRREGULAR
LE FUNDUS CDR 0.2:1 NRR HEALTHY
FR PRESENT
VESSELS NORMAL
NO TREATABLE LESIONS IN PERIPHERY

Condition at Discharge

Vision EXENTERATED
Anterior Seg. WOUND HEALTHY
SUTURES INTACT

IOP

Posterior Seg.

EXENTERATED
EXENTERATED

Advice During Discharge

Oral

SYP AUGMENTIN 2.5ML TDS (228.5/5ML)
FOR 5 DAYS
SYP DIGENE 1/2 TSP OD BBF FOR 5 DAYS
SYP PCM 2.5ML (250/5ML) FOR 5 DAYS

Topical

E/O OCUPOL BD FOR LOCAL APPLICATION

Position

Follow up

WITH DR HIMANI IN OPD 35A ON 22/8/25 AT
9AM
COLLECT HPE REPORT FROM

(Tue/Fri)

Tendly a commode
in Dharmachakra

7th FLOOR

AIIMS FREE GENERIC PHARMACY
MEDICINE RECEIVED

DATE
SIGN

15/8/25

(Wk)

Signature of Senior Resident

Prepared By: Dr. MAYANK

Signature Of Senior Resident

दिनांक - Date

उपचार - Treatment

14/02/25

✓ Winkley at the stairs urgently
uueey

(28) 4.14 for PSC → (PSC) → no
(water bath) more lesion
uueey grossly aneurysm
globe indentation

Insu. photos given.

* Paediatric Emergency

↓ 4/11. fever 4 days (on treatment)
→ Evaluate & Please Provide
clearance for CECT Head & orbit. you

18/02/25 (62) (R) Panaffin Gauge Dressing.

→ (2pm) 19 of clinic for consultant opinion Dr. Savani.

नैत्र ईश्वरीय सर्वश्रेष्ठ उपहार है जिनका मनुष्य जीवन में दान करना परमश्रेष्ठ है।
इनकी पूर्ण रक्षा कीजिए ताकि ये अपनी रक्षा कर सकें।

Eyes are God's most precious gift to man kind and eye donation is the most noble deed.
Take full care of them so that they can take care of you.

दिनांक - Date

उपचार - Treatment

17 JUN 2025

① follows light
myopia

② MSPL eye

contin paraffin
gaze
clustering

Eye mist gel

Caroline
Flu after 3rd cycle

in myopia
cognition
cornea - Experiencing
hereditary

Dr. R.P. Centre for Ophthalmology
Dr. R.P. Centre for Ophthalmology
Dr. R.P. Centre for Ophthalmology
Dr. R.P. Centre for Ophthalmology
Dr. R.P. Centre for Ophthalmology
Dr. R.P. Centre for Ophthalmology
Dr. R.P. Centre for Ophthalmology
Dr. R.P. Centre for Ophthalmology
Dr. R.P. Centre for Ophthalmology
Dr. R.P. Centre for Ophthalmology

BLOOMING LIVES FOUNDATION

नेत्र ईश्वरीय सर्वश्रेष्ठ उपहार है जिनका मनुष्य जीवन में दान करना परमश्रेष्ठ है।
इनकी पूर्ण रक्षा कीजिए ताकि ये अपनी रक्षा कर सकें।

Eyes are God's most precious gift to man kind and eye donation is the most noble deed.
Take full care of them so that they can take care of you.

CEMRI Brain & Orbit (Jan 25, 2025)

T₁ Hypointense, T₂ Hyperintense 20x27x25mm well defined encapsulated altered intensity mass lesion superiorly abutting SR in medial aspect & encasing Optic Nv. inferiorly posterosuperior aspect of (R) Globe causing its anterior displacement.

CECT Head & Orbit (18/2/25)

ST soft tissue lesion 3.1x with feeder vessels. lesion causing inferomedioanterior displacement of globe. No bony erosion.

USG Doppler

Solid mass with ↑ Vascularity & Few Cystic spaces.

HPE [Incisional Biopsy] (10/3/25)

(R) Orbital Mass → Undifferentiated Tumor Cells around blood vessels, Schiller Duval Bodies ⊕
IHC: SALL4, PLAP, CK, GATA3 ⊕ve
Desmin ⊖ve
→ Endodermal Sinus Tumor

CEMRI Brain & Orbit (5/4/25)

50x45x52mm Large retroorbital Mass lesion extending to orbital apex.

FDG PET-CT (29/4/25)

3.2x3.2x3.1 Metabolically active soft tissue mass in (R) Orbit, Metabolically active (R) cervical level II LN ⊕, 3mm Pulmonary Nodule in (R) Lung upper ~~lobe~~ lobe → FDG uptake - nt

CECT Chest (12/6/25)

No q/o Metastasis, Bronchiolitis & Patchy Pneumonia

CEMRI Brain & Orbit (13/6/25)

well defined T₁ Isointense & T₂ iso-hyperintense mass ~ 25mm with Homogenous contrast enhancement [S/p 2 cycles of chemo]

CEMRI Brain & Orbit (24/7/25)

25x26x25mm Heterogenous mass lobulated causing stretching & thinning of Optic Nv.

CECT Chest (29/7/25)

Complete resolution of Bronchiolitis & Patchy Pneumonia

PET-Scan charges
 To be exempted, on the
 recommendation of
 treating faculty.

दिनांक Date
 30/4/25

सुरिन्दर पाल कौर / SURINDER PAL KAUR
 शिक्षिता संपन्न अध्ययन अधिकारी
 Medical Social Welfare Officer
 20, एनडीए इमारत, 33, विमान रोड, / Dr. R.P. Centre
 400 001, नई दिल्ली / ALLMS, New Delhi-110029

उपचार - Treatment

DOA
 22/4/2025
 Wood 13
 2:30pm

Kindly mention
 your plan of
 activity / chems require

BLOOMING LIVES FOUNDATION

01/4/2025
 01/4/2025

नेत्र ईश्वरीय सर्वश्रेष्ठ उपहार है जिनका मनुष्य जीवन में दान करना परमश्रेष्ठ है।
 इनकी पूर्ण रक्षा कीजिए ताकि ये अपनी रक्षा कर सकें।
 Eyes are God's most precious gift to man kind and eye donation is the most noble deed.
 Take full care of them so that they can take care of you.

8130484693 - अवेता

ब. रो. वि. कार्ड
O.P.D. Card



अनुभाग व दिन
Section and Day V
मंगलवार व शुक्रवार
Monday & Friday

कमरा नंबर
Cabin No.

डा. राजेन्द्र प्रसाद नेत्र विज्ञान केन्द्र

DR. RAJENDRA PRASAD CENTRE FOR OPHTHALMIC SCIENCES

UNIT: 108103032 Date: 28/02/2025 11:58:55 AM

CR No.: R-009561-25 Ward Name: RPC 1B Bed No: 137

Name: MISS ANJALI KUMARI

Age: 1Y 6M 24D F

Unit In-charge: Dr. M. S. Bajaj

Unit-V

ACCOUNTS-21-77973/202425 RS 110

Address: BIHAR

राज का एकक
Unit

पता
Address

दिनांक DATE निदान DIAGNOSIS

Anjali Kumari

उपचार Treatment

21
Main Aims

- Hb
- BT
- CT
- PT/INR
- CBC
- LFT
- KFT

PT-010325002 108103032

LC0103251729 108103032

LH01032501211 108103032

LB010325158 108103032

ANJALI KUMARI

रक्षित रखें तथा अस्पताल में दिखाने के समय हर वक्त साथ लायें।

Keep this Card safely and bring it on your follow-up visits.

2. कूड़ा कर्कट केवल कूड़ेदान में ही डालें 3. थूकिये नहीं

2. Use Dustbin

3. No Spitting

प्रयोगशाला कायचिकित्सा विभाग
DEPARTMENT OF LABORATORY MEDICINE
रुधिर विज्ञान
Hematology
अखिल भारतीय आयुर्विज्ञान संस्थान, अंसारी नगर, नई दिल्ली-110029
All India Institute of Medical Sciences, Ansari Nagar, New Delhi-110029

108103032
Name : Miss ANJALI KUMARI
2 years 3 days
Unit-II
Hematology
04/02/2025 08:40 AM
08/08/2025 12:44 am
Report Generated Date:
Recommended By: Mrs. DR.SHIVEHA VERMA
Sex : Female
Sample Received Date : 07/08/2025 08:25 PM
Department : Paediatrics
Unit Incharge :
Lab Sub Centre: Hematology (Ward)
Sample Collection Date: 07/08/2025 07:15 PM
Dept / IRCH No: 2025005014718
Lab Reference No: 789

Sample Details : HMW-0708250900

Report

Test Name	Result	Comment	Normal Range
CBC PACKAGE			
Hb(SLS-photometry)	11.7 g/dL		• 11 - 14 g/dL
HCT (Cumulative Pulse Height Detection)	43.0 %		• 34 - 40 %
RBC COUNT (Hydrodynamic Focusing DC Detection)	5.44 $10^6/\mu\text{L}$		• 4 - 5.2 $10^6/\mu\text{L}$
T.L.C (Fluo.flowcytometry)	11.35 $10^3/\mu\text{L}$		• 5 - 15 $10^3/\mu\text{L}$
PLATELET COUNT (Hydrodynamic Focusing DC Detection)	405 $10^3/\mu\text{L}$		• 200 - 490 $10^3/\mu\text{L}$
MCV (Calculated)	79.0 fL		• 75 - 87 fL
MCH (Calculated)	21.5 pg		• 24 - 30 pg
MCHC (Calculated)	27.2 g/dL		• 31 - 37 g/dL
RDW CV (Calculated)	27.5 %		• 11.6 - 14 %
NEUTRO (Fluo.flowcytometry)	29.7 %		• 30 - 60 %
LYMPHO (Fluo.flowcytometry)	60.1 %		• 29 - 65 %
MONO (Fluo.flowcytometry)	8.1 %		• 2 - 10 %
EOSINO (Fluo.flowcytometry)	1.5 %		• 1 - 4 %
BASO (Fluo.flowcytometry)	0.6 %		• 0 - 1 %
NUCLEATED RBC	0.0		
ABSOLUTE NEUTROPHIL COUNT (Calculated)	3.37 $10^3/\mu\text{L}$		• 1.5 - 8 $10^3/\mu\text{L}$
ABSOLUTE LYMPHOCYTE COUNT (Calculated)	6.82 $10^3/\mu\text{L}$		• 6 - 9 $10^3/\mu\text{L}$
ABSOLUTE MONOCYTE COUNT (Calculated)	0.92 $10^3/\mu\text{L}$		• 0.2 - 1 $10^3/\mu\text{L}$
ABSOLUTE EOSINOPHIL COUNT (Calculated)	0.17 $10^3/\mu\text{L}$		• 0.1 - 1 $10^3/\mu\text{L}$
RDW CV (Calculated)	27.5 %		• 11.6 - 14 %
ABSOLUTE BASO COUNT (Calculated)	0.07 $10^3/\mu\text{L}$		• 0.02 - 0.1 $10^3/\mu\text{L}$

Over All Comment :

ried Signatory
ar Sehgal

Verified By
drvidhilabmed

दिनांक - Date

उपचार - Treatment

CECT orbit + Head

→ Heterogenous enhancing predom. solid
retrobulbar mass, intracanal mass
↓
bone erosion

d/d → RMS (Rhabdomyosarcoma)
- Neuroblastoma mets

Adv
CxN

- CBC + peripheral smear

- come in OP clinic
Room no. (19) at 2pm

↓
c/s/b Dr. Sahil (Consultant unit - V)

Advice (R) Tumor Biopsy ↓ GA
↓ Admission

AIK * PAC clinic clearance

→ CBC + peripheral smear

LFT, RFT, Electrolytes

Paraffin Gauge dressing
change

(62)

Senior Resident

Sciences

RB-200225009 108103032

RB-200225008 108103032

ANJALIKUMARI

Kindly accommodate
in Dharamsala

SR V

URGENT
Do not cancel please

28/02/2025
ward
1B
7:30am

नेत्र ईश्वरीय सर्वश्रेष्ठ उपहार है, जिनका म
इनकी पूर्ण रक्षा कीजिए ताकि

Eyes are God's most precious gift to man kind

Take full care of them so that

noble deed.

ब. रो. वि. कार्ड
O.P.D. Card



अनुभाग व दिन
Section and Day V
मंगलवार व शुक्रवार
Tuesday & Friday

कमरा नंबर
Cabin No.

डा. राजेन्द्र प्रसाद नेत्र विज्ञान केन्द्र
अ. भा. आयु. सं., नई दिल्ली-110029

Dr. Rajendra Prasad Centre for Ophthalmic Sciences
A.I.I.M.S., New Delhi-110029

यू.एच.आई.डी. संख्या

आचार्य एम.एस. बजाज का एकक
Prof. M.S. Bajaj's Unit

UHID No.

108103032

रोगी का नाम Name of the Patient	पुत्र/पुत्री/पत्नी S/D/W	लिंग Sex	आयु Age	पता Address
Anjali Kumari				

दिनांक DATE	निदान DIAGNOSIS
----------------	--------------------

उपचार Treatment

NRC Review by Dr. Sanjay

H/O Trauma to RE from bench corner
(wooden) 1 month back

↓
after 15 days, H/O proptosis
(axial)

H/O watering, redness.

Temporal palpable mass

? Translucant tumor.
? orbital FB.

कृपया इस कार्ड को सुरक्षित रखें तथा अस्पताल में दिखाने के समय हर वक्त साथ लायें।
Kindly keep this Card safely and bring it on your follow-up visits.

- धूम्रपान निषेध 1. No Smoking
- कूड़ा कर्कट केवल कूड़ेदान में ही डालें 2. Use Dustbin
- थूकिये नहीं 3. No Spitting

ब. रो. वि. कार्ड O.P.D. Card

डा. राजेन्द्र प्रसाद नेत्र विज्ञान केन्द्र
अ. भा. आयु. सं., नई दिल्ली-110029

Dr. Rajendra Prasad Centre for Ophthalmic Sciences
A.I.I.M.S., New Delhi-110029



ये कार्ड सुरक्षित रखें
जो आप ही है मालिक है

अनुभाग व दिन
Section and Day V
मंगलवार व शुक्रवार
Tuesday & Friday

कमरा नंबर
Cabin No.

यू.एच.
UHID

नाम

दिनांक
DATE

DR. RAJENDRA PRASAD CENTRE FOR OPHTHALMIC SCIENCES		
UHID: 108103032	Date: 22/04/2025 11:35:38 AM	
CR No.: R-017459-25	Ward Name: RPC 1B	Bed No: 146
Name: MISS ANJALI KUMARI	Unit In-charge: Dr. M. S. Bajaj	
Age: 1Y 8M 18D/F	Unit-V	
ACCOUNTS-21-4872/202526		RS. 105
D/O rudal yadav		
Address bihar BIHAR		



उपचार Treatment

23/4/25

(27)

CBC

LFT / KFT

HMW-2304250613 108103032
ANJALI KUMARI

LIC-2304250670 108103032
ANJALI KUMARI

कृपया इस कार्ड को सुरक्षित रखें तथा अस्पताल में दिखाने के समय हर वक्त साथ लायें।
Kindly keep this Card safely and bring it on your follow-up visits.

- धूम्रपान निषेध 1. No Smoking
- कूड़ा कर्कट केवल कूड़ेदान में ही डालें 2. Use Dustbin
- थूकिये नहीं 3. No Spitting

ब. रो. वि. कार्ड
O.P.D. Card

डा. राजेन्द्र प्रसाद नेत्र विज्ञान केन्द्र
अ. भा. आयु. सं., नई दिल्ली - 110029

Dr. Rajendra Prasad Centre for Ophthalmic Sciences
A.I.I.M.S., New Delhi-110029

यू.एच.आई.डी. संख्या
UHID No.

आचार्य एम. एस. बजाज का एकक
Prof. M. S. Bajaj's Unit

दृष्टि

यह अस्पताल एक
जो अंग है व सन्तति है

अनुभाग व दिन
Section and Day
मंगलवार व शुक्रवार
Tuesday & Friday

V

कमरा नंबर
Cabin No.

रोगी का नाम Name of the Patient	पुत्र/पुत्री/पत्नी S/D/W	लिंग Sex	आयु Age	पता Address
दिनांक DATE	निदान DIAGNOSIS			
30/7/25	उपचार Treatment C/S/B Pro. away consultant Radiology. (I.N.R.C). - compared to Earlier scan, now the globe is visible - there is 25% reduction in size of tumor but not sufficient enough to operate the tumor. it is still inoperable. - Advice - to go ahead & 4th cycle of chemo. and follow up with repeat scan for NRC.			

कृपया इस कार्ड को सुरक्षित रखें तथा अस्पताल में दिखाने के समय हर वक्त साथ लायें।

Kindly keep this Card safely and bring it on your follow-up visits.

- धूम्रपान निषेध
- कूड़ा कर्कट केवल कूड़ेदान में ही डालें
- थूकिये नहीं
- No Smoking
- Use Dustbin
- No Spitting

25/9/24

clo . (R) or Lital your sac tumour

Stage IV

Magic $\rightarrow$ SRI

3 cycles PEB

PR

orbit exentration done on 16/9/25

received 4th cycle PEB from 15/9/25 to 19/9/25

3/9/24 $\rightarrow$ CBC $\rightarrow$ 8 $\rightarrow$ 12730 $\rightarrow$ 5:836
3610
RF T/LFT $\rightarrow$ AFP $\rightarrow$ 3.3

cough x4 day

No fever

no fast breathing

HR $\rightarrow$ 110

RR $\rightarrow$ 26

PP $\rightarrow$ 11/11

RS: PE = BS w/

CVS: S1S2 heard

PA: left NT

CNS: a/c 15/15, 24

Mar
 can't be
 23/7/14

30/7/25

C/o
 (R) Orbital yst / stage IV / Age < 11y
 MAGIC SR 1.

Post 3 # PEb. → PR.

Baseline

~~Baseline~~
 size

AFP

50x45x52 (5/4/25)

2542 ng/ml

Post 3 #

25x26x25 mm (24/8/25)

23.9 ng/ml

Person

Over all ⇒ partial response

Adv

- consider early ~~en~~ surgery ↓ RPC
 & reserve. 1th # for post sx as
 consolidation.

- RPC date today.

- R/W after sx date, F/U on 4/8/25 in
poe

- If sx delay, consider # 4 after D/w
faculty

Rel